Flutter Gauche

Dr Durand & Dr Rosier

Décembre 2019 - Infirmerie Protestante

A.D.R.I.S
ASSOCIATION DE RYTHMOLOGIE INTERVENTIONNELLE & STIMULATION

Cas clinique

- Terrain : femme, 65 ans
- ATCD :
    - ablation de FA (déconnexion des veines pulmonaires 2017)
- HDLM :
    - flutter atypique 120 bpm

A.D.R.I.S
ASSOCIATION DE RYTHMOLOGIE INTERVENTIONNELLE & STIMULATION

ECG de départ

Tachy 1:1 – Cycle 515ms

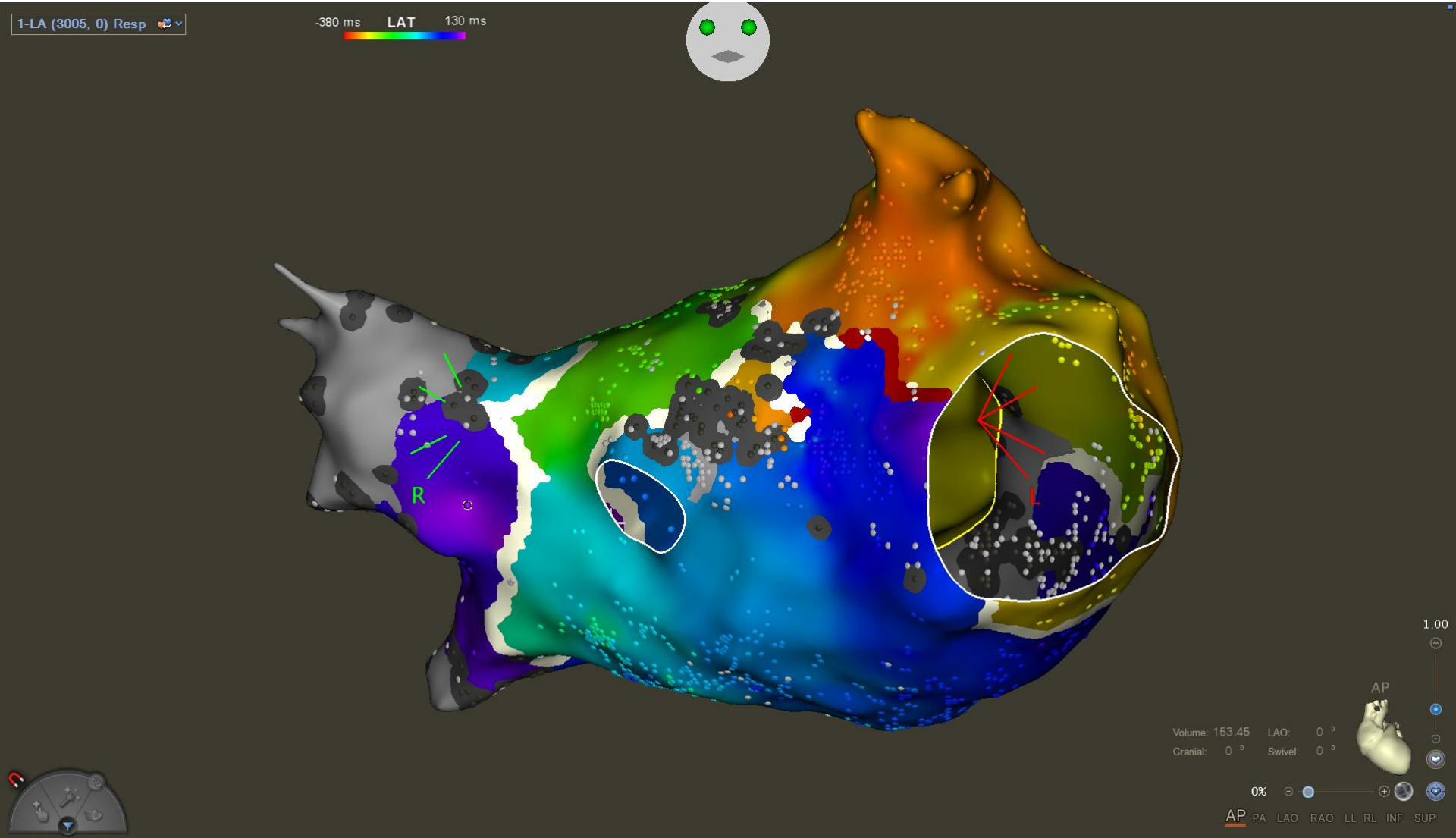

Vue AP - Boucle antérieure

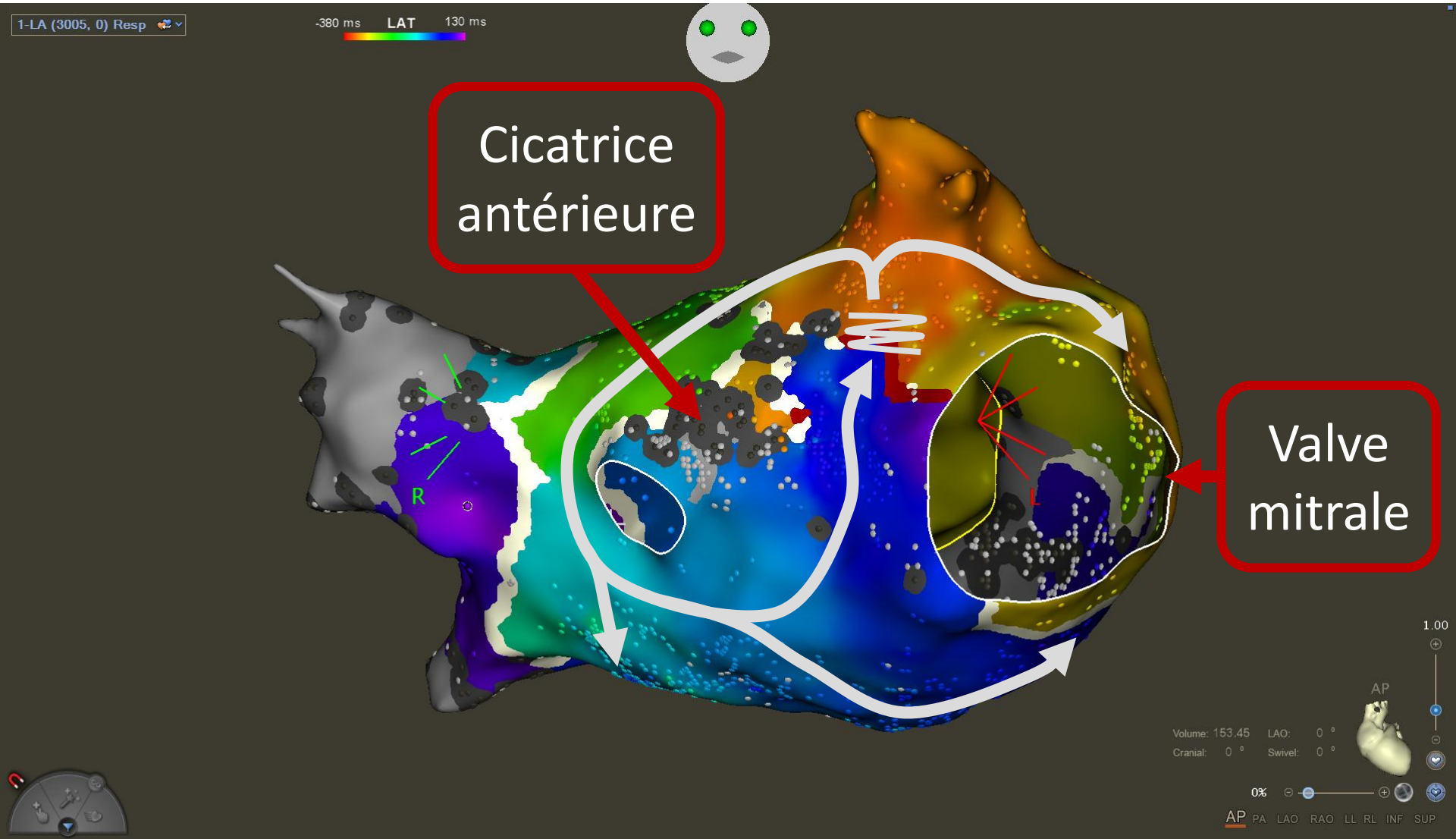

Vue AP - Boucle antérieure

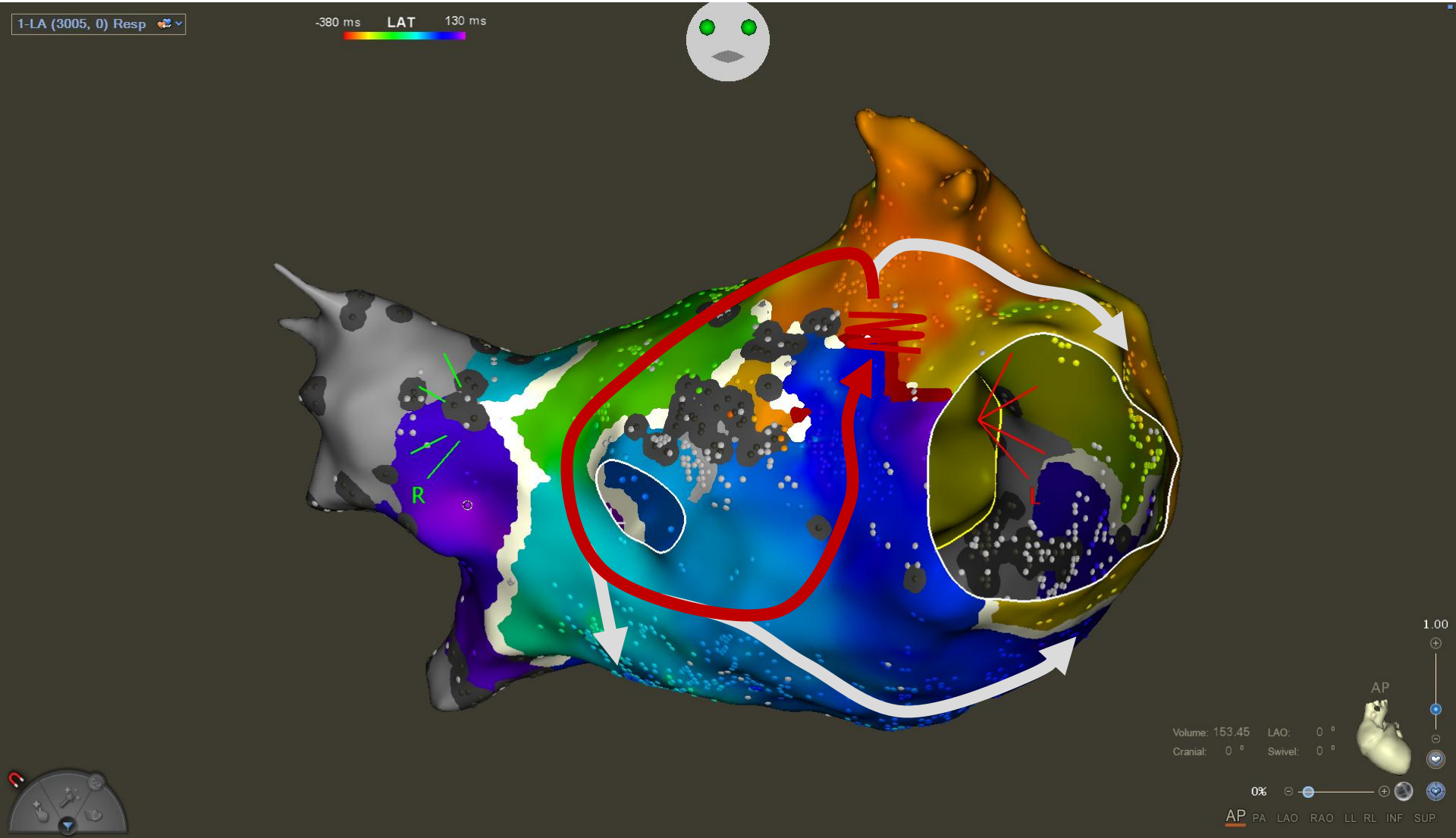

Vue AP - Coherent mapping

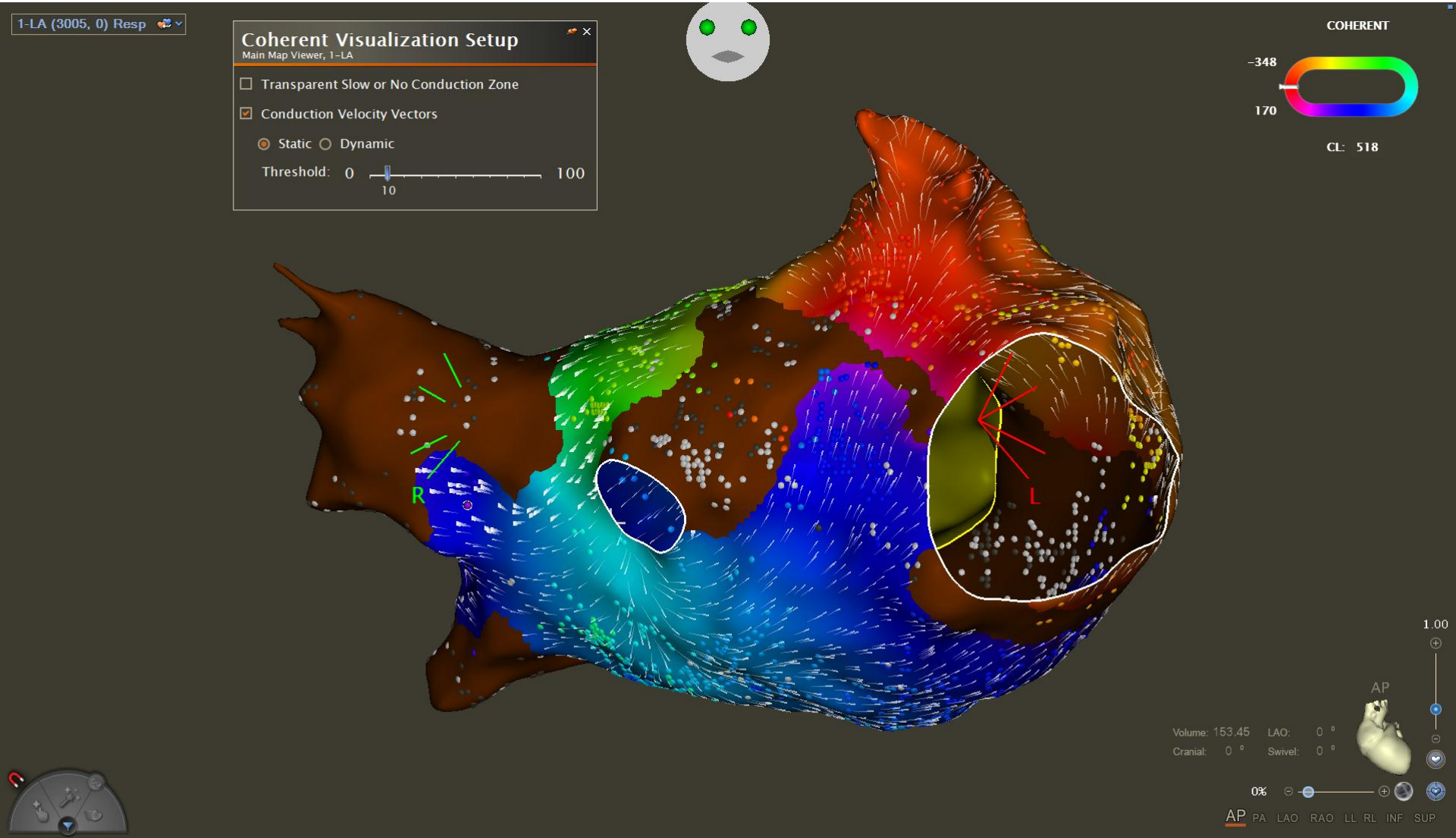

Vue AP - Boucle antérieure

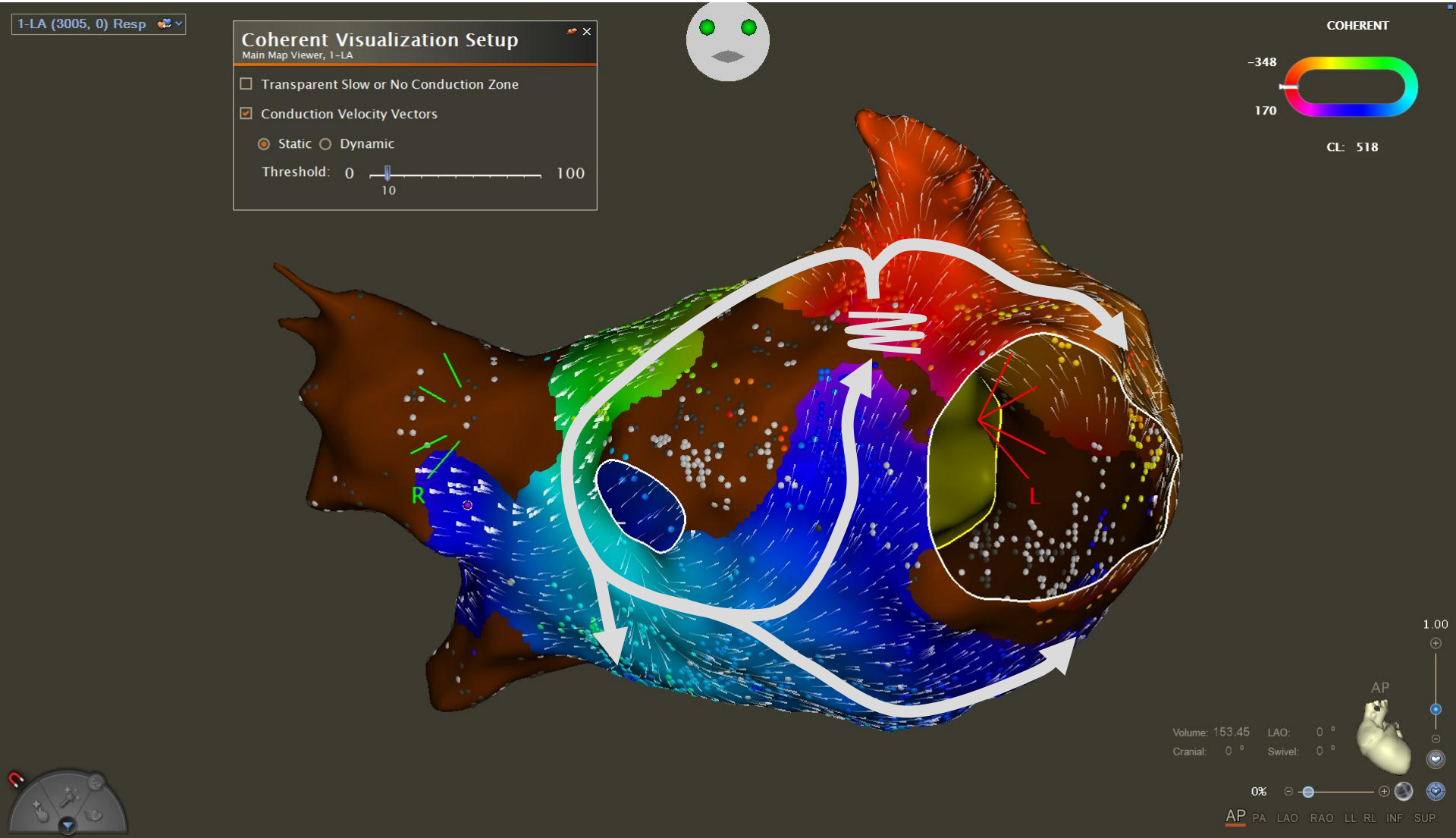

Vue AP - Boucle antérieure

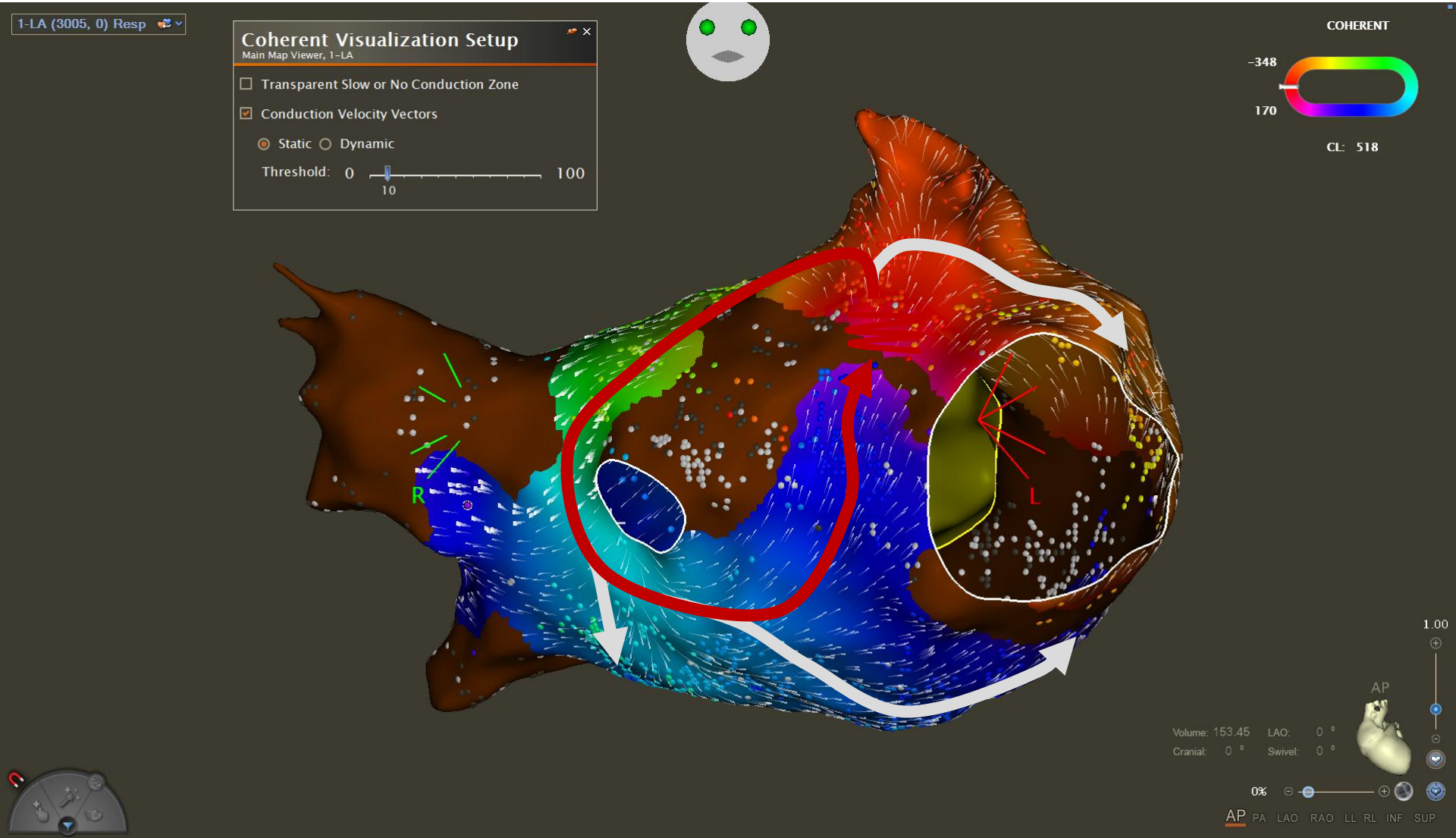

Vue PA – Cycle 515ms

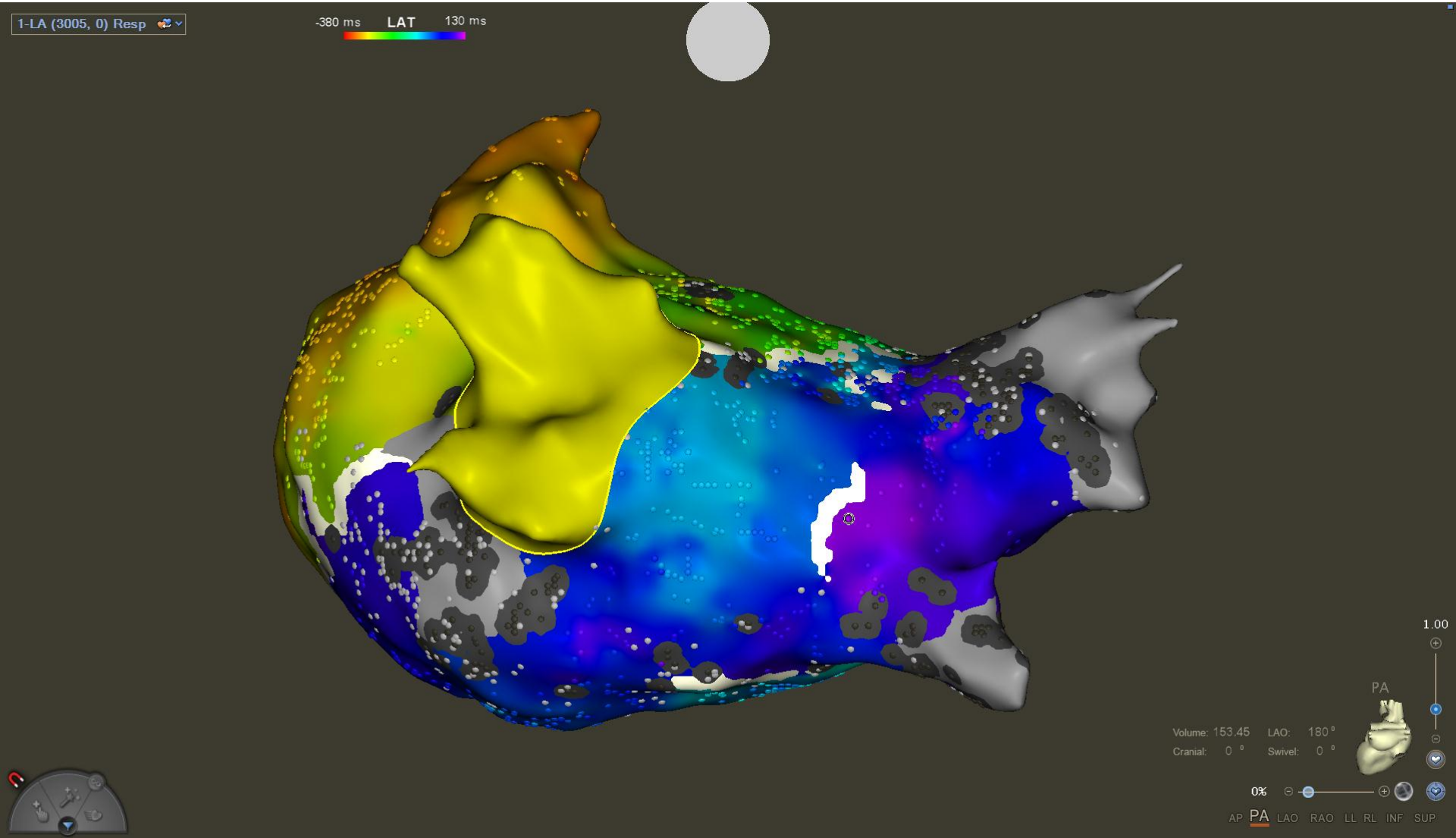

Vue PA – Passage toit

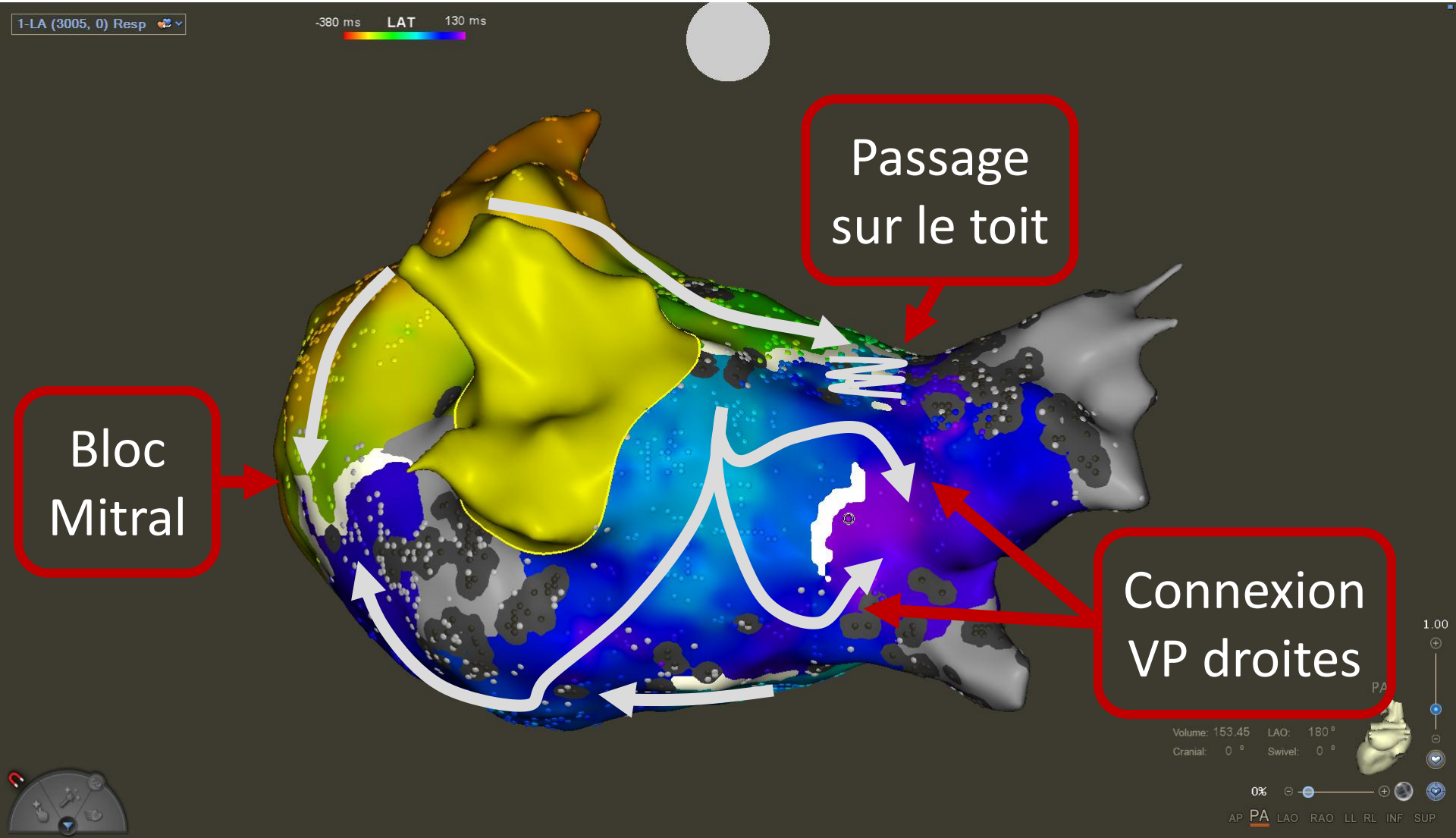

Vue Lat droite – Cycle 515ms

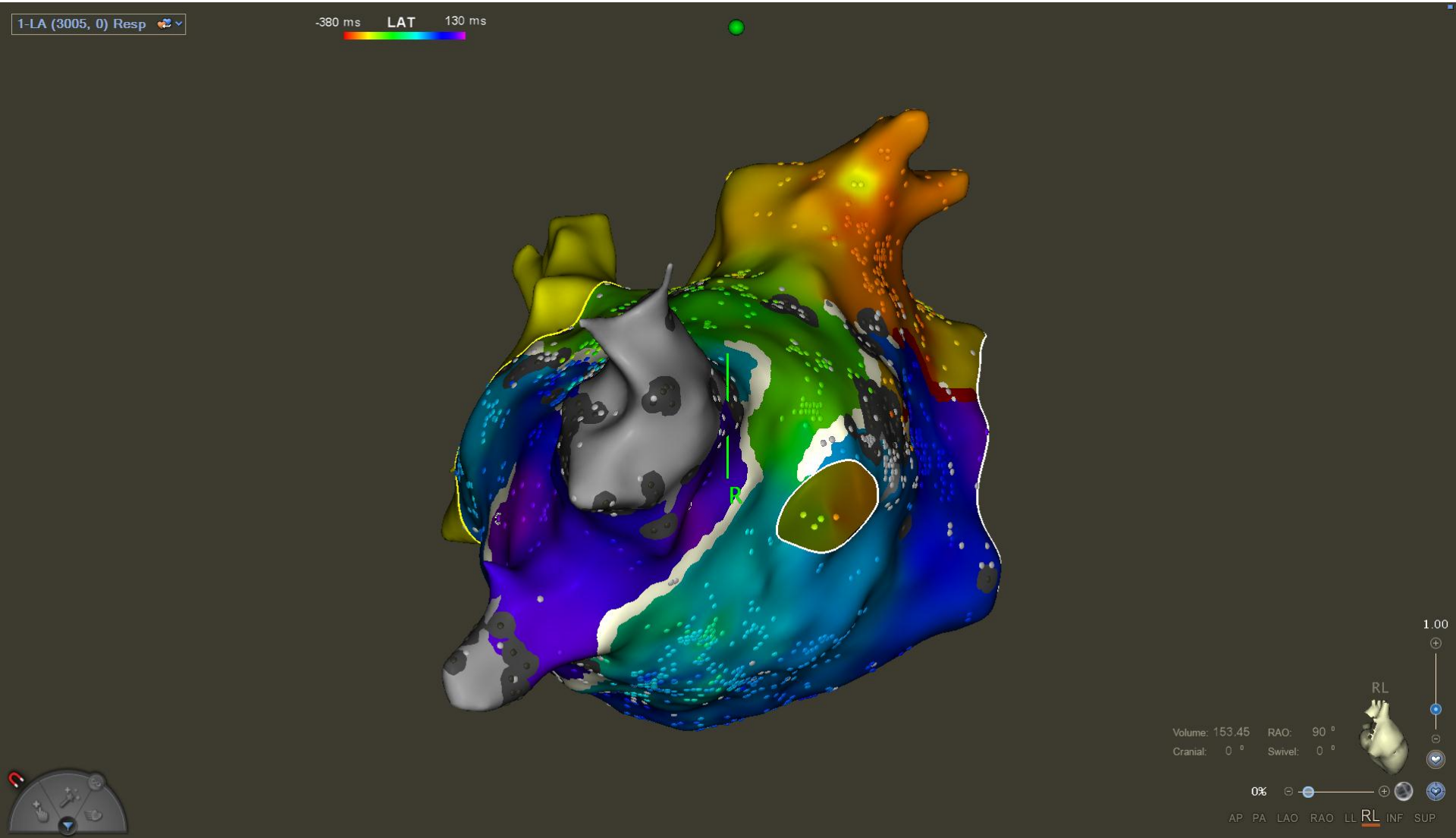

Vue Lat droite – Boucle antérieure

Vue Lat droite – Boucle antérieure

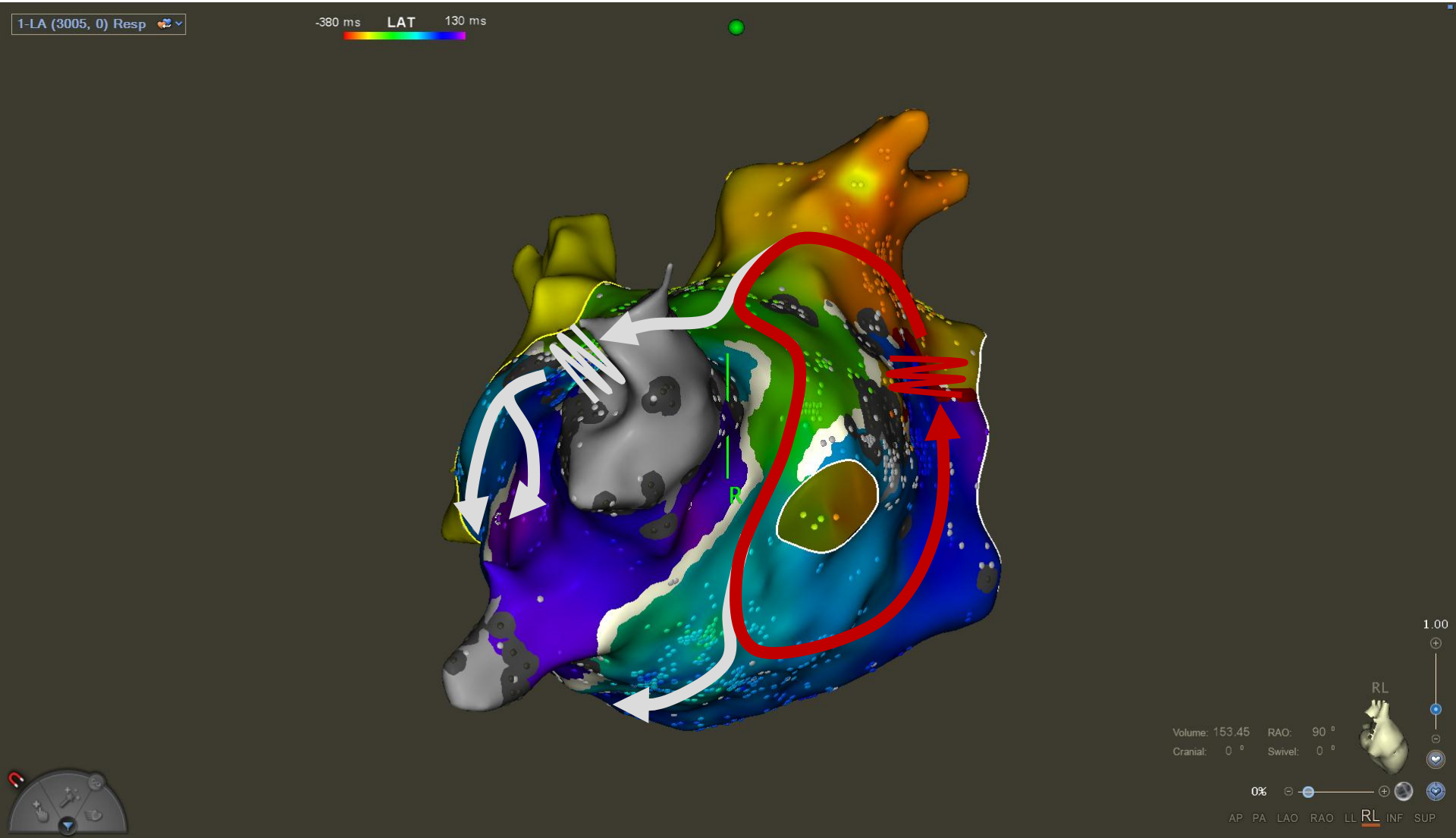

Tachy 1:1 – Cycle 515ms

- Circuit Principal:
  - Boucle antérieure autour d'une cicatrice
- Compréhension:
  - Bloc mitral
  - Passage par le toit
  - Connexion veines droits
- Stratégie d'ablation
  - Passage antérieure proche de la valve mitrale

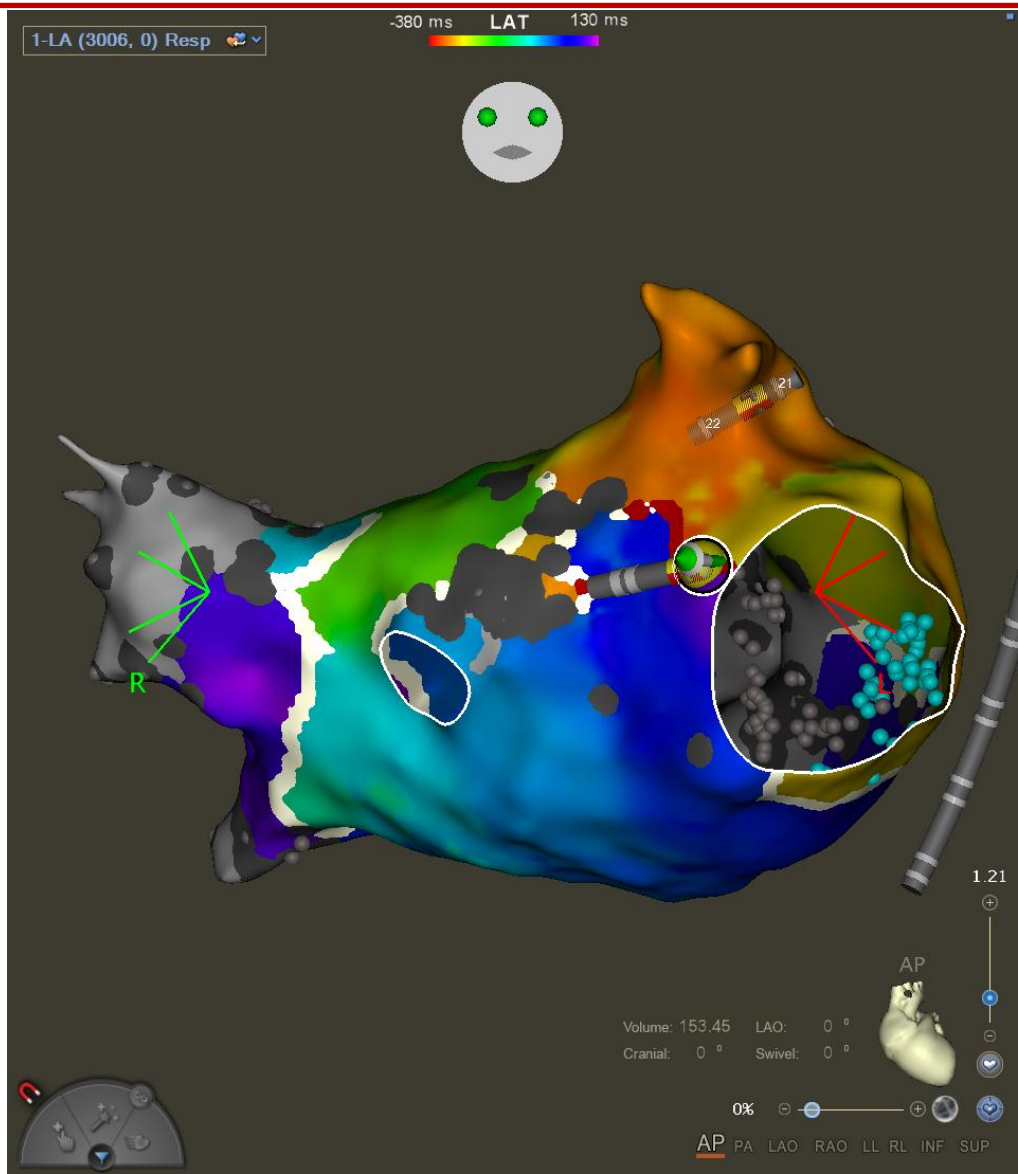

Ablation – Retour Sinusal

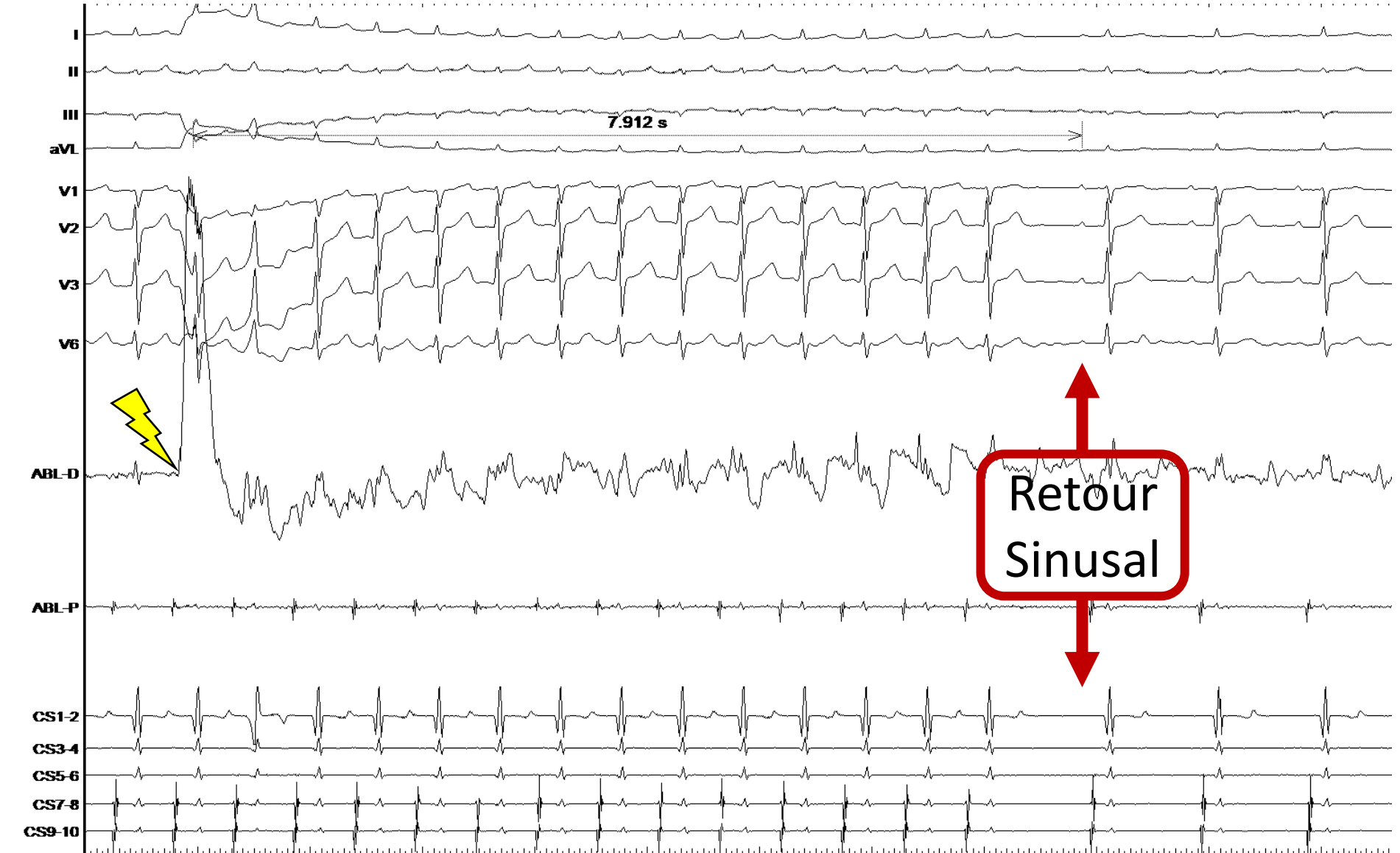

Résumé
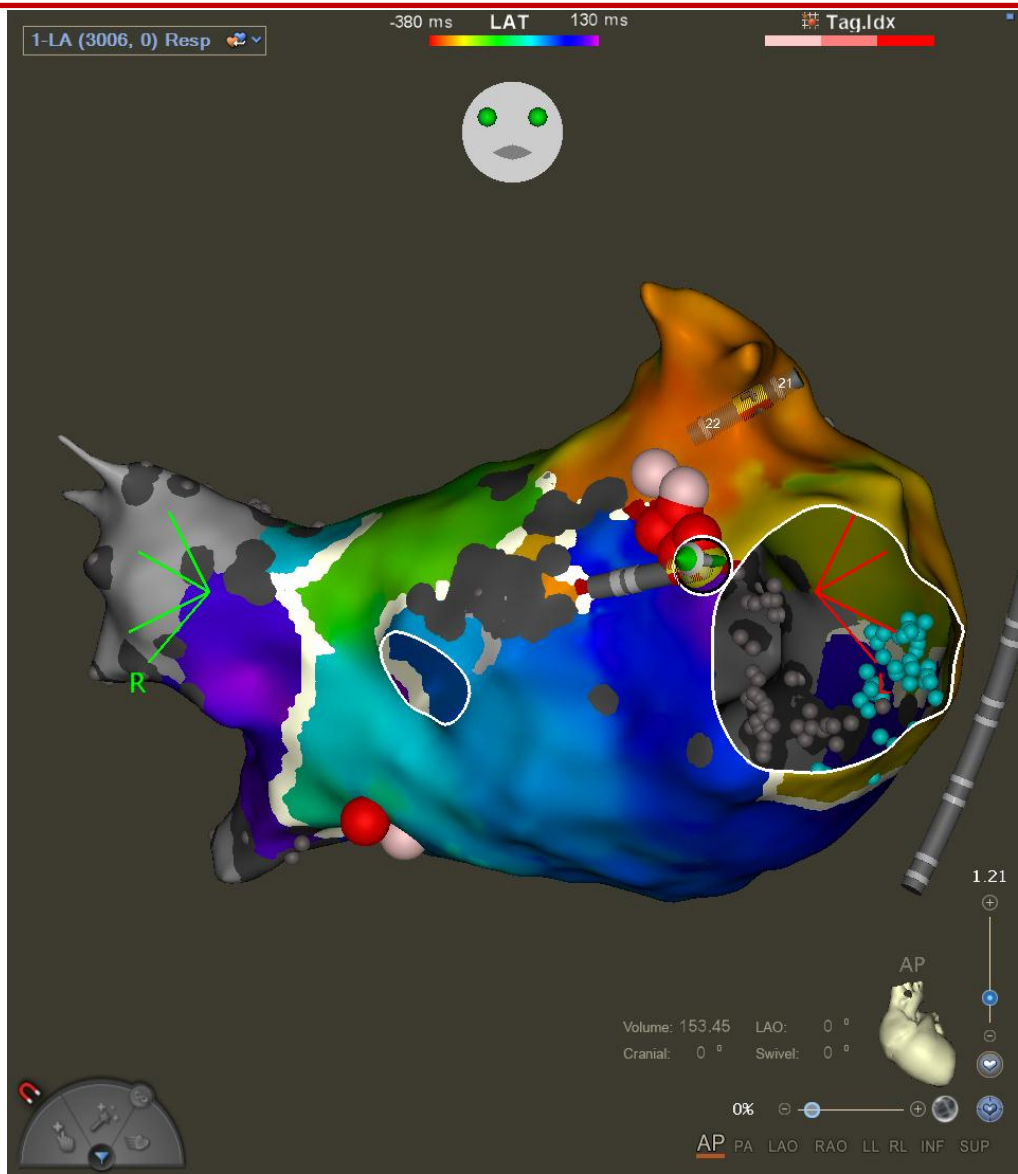
- Ablation :
  - 3:54 min de RF
  - 12 kJ de RF
- Matériel :
  - Pentaray Orange (Biosense)
  - Decanav Orange (Biosense)
  - STSF Noire (Biosense)